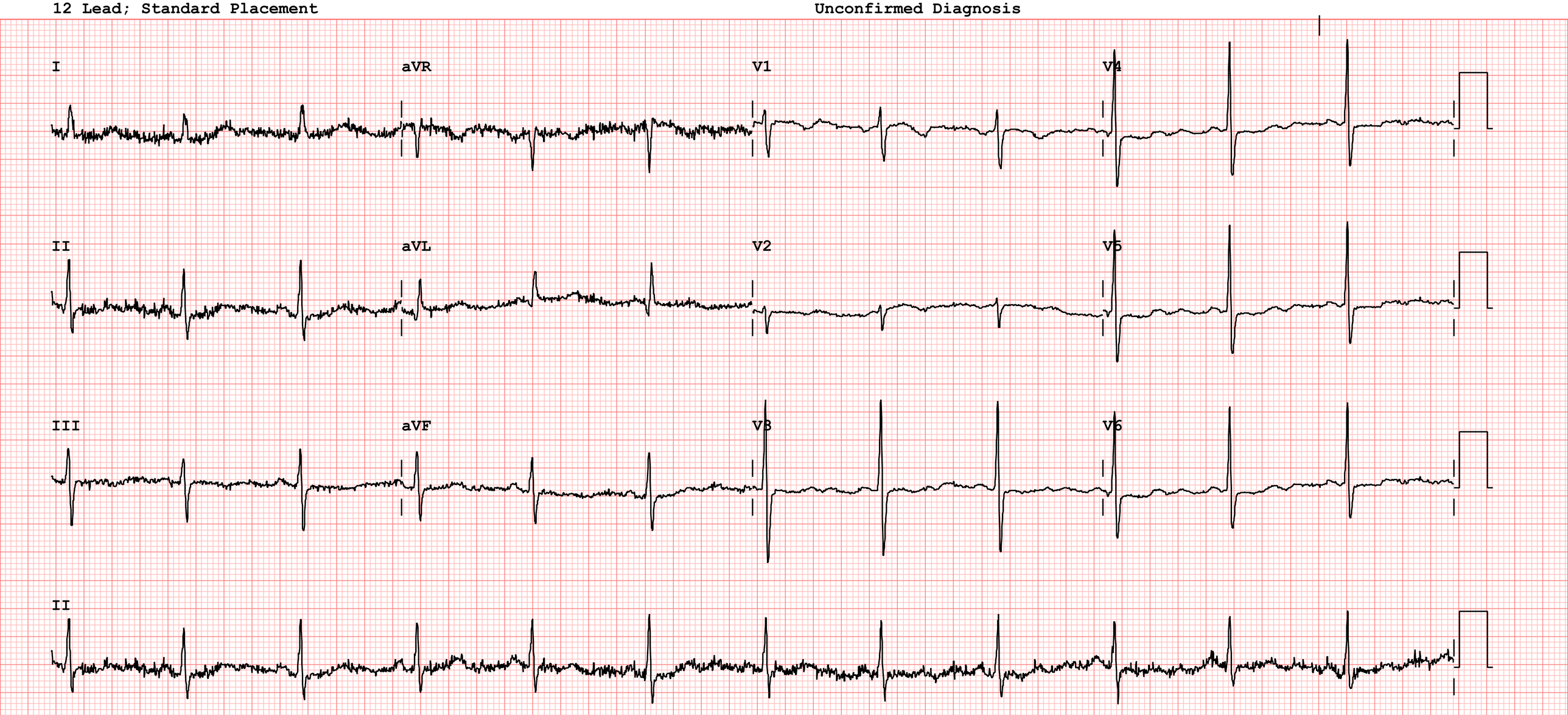
NERENDLA VENKATALAXMI 06/05/2022 17:16:01

70 Years Female SRINIVASA HEART CENTRE,HNK,WGL.

Rate	72	. SINUS RHYTHM.....normal P axis, V-rate 50- 99
RR	833	. BORDERLINE INTRAVENTRICULAR CONDUCTION DELAY.....QRSd >112mS
PR	149	. BORDERLINE T WAVE ABNORMALITIES.....T/QRS ratio < 1/20 or flat T
QRSD	112	. ARTIFACT IN LEAD(S) I,II,aVR,aVL,V1,V2,V3,V4,V5,V6
QT	430	
QTcB	471	
QTcF	457	
--AXIS--		
P	38	
QRS	10	
T	18	

- BORDERLINE ECG -

12 Lead; Standard Placement Unconfirmed Diagnosis



Device: Speed: 25 mm/sec Limb: 10 mm/mV Chest: 10.0 mm/mV F 60~ 0.15-150 Hz 100B CL P?